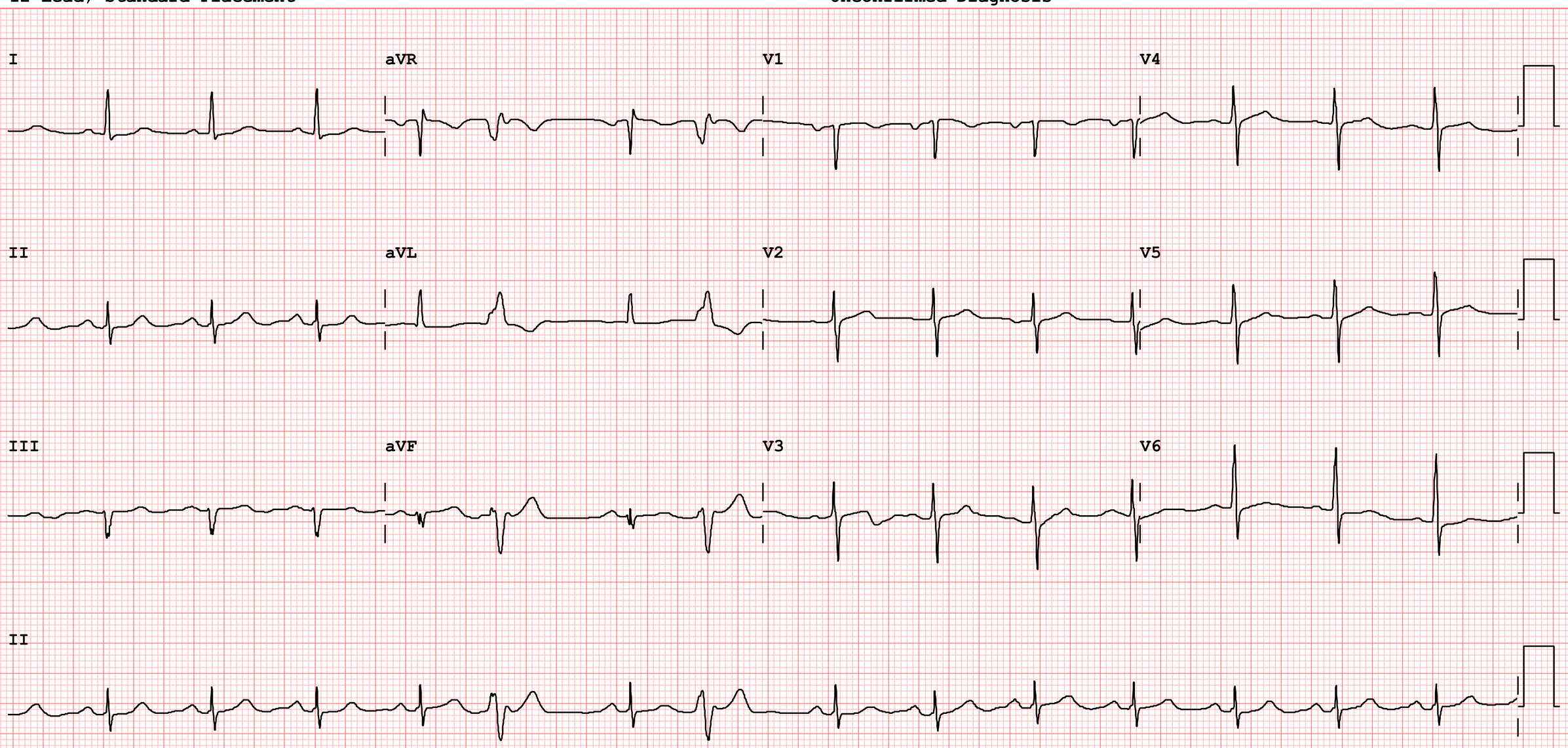
TARAMANDLA PREMSAGAR 05/10/2020 10:35:53

58 Years Male SRINIVASA HEART CENTRE,HNK,WGL.

Rate	89	. SINUS RHYTHM	normal P axis, V-rate 50- 99
RR	674	. VENTRICULAR BIGEMINY	bigeminy string>4 w/ V complexes
PR	163	. PROBABLE LEFT ATRIAL ENLARGEMENT	P >50mS, <-0.10mV V1
QRSD	82	. BORDERLINE LEFT AXIS DEVIATION	QRS axis (-15,-29)
QT	342	. BASELINE WANDER IN LEAD(S) V5	
QTcB	417		
QTcF	390		
--AXIS--			
P	37		
QRS	-19		
T	51		

- ABNORMAL ECG -

12 Lead; Standard Placement Unconfirmed Diagnosis



Device: Speed: 25 mm/sec Limb: 10 mm/mV Chest: 10.0 mm/mV F 60~ 0.15-150 Hz 100B CL P?